

# Journal of Health and Medical Sciences

Shil, Bimal Chandra, Saha, Madhusudan, Uddin, Royes Md., Saifullah, ANM, Mahbub, Imteaz, and Rashid, Md. Mamun-Ur. (2019), Idiopathic Acute Pancreatitis (IAP): The Value of Endoscopic Ultrasound. In: *Journal of Health and Medical Sciences*, Vol.2, No.2, 224-229.

ISSN 2622-7258

DOI: 10.31014/aior.1994.02.02.41

The online version of this article can be found at: https://www.asianinstituteofresearch.org/

Published by: The Asian Institute of Research

The *Journal of Health and Medical Sciences* is an Open Access publication. It may be read, copied, and distributed free of charge according to the conditions of the Creative Commons Attribution 4.0 International license.

The Asian Institute of Research *Journal of Health and Medical Sciences* is a peer-reviewed International Journal. The journal covers scholarly articles in the fields of Medicine and Public Health, including medicine, surgery, ophthalmology, gynecology and obstetrics, psychiatry, anesthesia, pediatrics, orthopedics, microbiology, pathology and laboratory medicine, medical education, research methodology, forensic medicine, medical ethics, community medicine, public health, community health, behavioral health, health policy, health service, health education, health economics, medical ethics, health protection, environmental health, and equity in health. As the journal is Open Access, it ensures high visibility and the increase of citations for all research articles published. The *Journal of Health and Medical Sciences* aims to facilitate scholarly work on recent theoretical and practical aspects of Health and Medical Sciences.



ASIAN INSTITUTE OF RESEARCH



# Idiopathic Acute Pancreatitis (IAP): The Value of Endoscopic Ultrasound

Bimal Chandra Shil<sup>1</sup>, Madhusudan Saha<sup>2</sup>, Md. Royes Uddin<sup>3</sup>, ANM Saifullah<sup>4</sup>, Imteaz Mahbub<sup>5</sup>, Md. Mamun Ur-Rashid<sup>6</sup>

<sup>1</sup>Associate Professor, Department of Gastroenterology, Sir Salimullah Medical College, Dhaka, Bangladesh. Email:bimalcshil@gmail.com

<sup>2</sup> Professor, Department of Gastroenterology, North East Medical College, Sylhet, Bangladesh.

<sup>3</sup> Assistant Professor, Department of Gastroenterology, Sir Salimullah Medical College, Dhaka, Bangladesh.

<sup>4</sup>Assistant Professor, Department of Gastroenterology, Sir Salimullah Medical College, Dhaka, Bangladesh.

<sup>5</sup> MD Resident (Phase-B), Department of Gastroenterology, Sir Salimullah Medical College, Dhaka, Bangladesh.

<sup>6</sup>MD Resident (Phase-B), Department of Gastroenterology, Sir Salimullah Medical College, Dhaka, Bangladesh.

Corresponding author: Dr. Bimal Chandra Shil, Associate Professor, Department of Gastroenterology, Sir Salimullah Medical College, Dhaka, Bangladesh. Mobile: +8801720038611. Email:bimalcshil@yahoo.com;drbimalshil@gmail.com.

# Abstract

Introduction: Acute pancreatitis with unknown etiology comprises about 10-30% of all cases of acute pancreatitis. Endoscopic ultrasound is an important tool for revealing etiologies of the unknown causes of acute pancreatitis. The aim of this study was to evaluate the role of endoscopic ultrasound in sorting out the cause of idiopathic acute pancreatitis. Materials & Methods: It was a cross-sectional study which was carried out in the department of gastroenterology of Sir Salimullah medical college & Mitford hospital from January 2013 to December 2017. A total of 109 patients suffering from acute idiopathic pancreatitis were enrolled in this study. Underlying etiologies could not be detected after thorough history, physical examinations, blood tests, ultrasonography, CT, and/or MRI. These patients underwent endoscopic ultrasound under proper sedation after taking informed consent. Results: Among the 109 patients, 67 were male and 42 were female (P=0.03). Number of patients below 40yrs of age were 67 and above 40 years of age were 42 (P=0.01). Moreover, 81 patients had their gall bladder in situ and 28 had previous history of cholecystectomy (P=0.001). Microlithiasis 20 (24.6%), common bile duct stone or sludge 20 (24.6%), ampullary neoplasm 20 (24.67%), early stage of chronic pancreatitis 12 (14.8%), biliary ascariasis 08 (9.8%), small pancreatic head tumor 02 (2.5%) and pancreatic divisum 02 (2.5%) were found out as the underlying etiologies of idiopathic acute pancreatitis patients who had intact gall bladder. In patients who underwent cholecystectomy; endoscopic ultrasound revealed chronic pancreatitis 04 (14.3%), common bile duct stone or sludge 20 (24.6%), biliary ascariasis 06 (21.4%) and ampullary neoplasm 01 (3.5%) as the hidden causes of idiopathic acute pancreatitis. Conclusion: Gastroenterologists face difficulties to diagnose the actual etiology of idiopathic acute pancreatitis. As endoscopic ultrasound shows high efficacy and accuracy to detect etiologies in such cases; it can be included as a first line investigation in idiopathic acute pancreatitis.

Keywords: Endoscopic Ultrasound, Idiopathic Acute Pancreatitis, Microlithiasis, Common Bile Duct Stone, Gall Bladder Stone.

#### Introduction

Inflammation of pancreas without any previous morphological changes on imaging studies is termed as acute pancreatitis (Bradley, 1993). Biliary stones, alcohol, hypercalcemia, hypertriglyceridemia, drugs and trauma are the common causes of acute pancreatitis (Al Haddad & Wallace, 2008). The etiology of acute pancreatitis remains idiopathic in about 10-30% of patients even after thorough history, examination and noninvasive imaging studies (Villa, 2010). So, idiopathic acute pancreatitis is a diagnostic and therapeutic challenge for gastroenterologists (Al Haddad & Wallace, 2008). It is more prone to develop recurrence and also related to disease-specific morbidity and mortality (Saleem et al, 2015). In this context, endoscopic ultrasound may help to identify the exact underlying etiology (Villa et al, 2010; Frossard et al, 2000; Tandon & Topazian, 2001; Coyle et al, 2002; Liu et al, 2000; Yousoff, Raymond & Sahai, 2004). It is a minimally invasive test which can provide high-resolution visualization of the pancreas (Sivak & Kaufmann, 1986; Hisanga et al, 1980).

It is found that microlithiasis is a major cause of idiopathic acute pancreatitis with gall bladder in situ. On the other hand, chronic pancreatitis is the common cause in patients' previously undergone cholecystectomy (Ros et al, 1991). Previously, microscopic examination of bile (Ros et al, 1991;Neoptolemos et al, 1988), endoscopic retrograde cholangiopancreatography (ERCP) (Neoptolemos et al, 1988;Gregor, Ponich & Detsky, 1996)and magnetic resonance cholangiopancreatography (MRCP) (Testoni et al, 2008) have been used to find out the actual etiology of idiopathic cases. But ERCP has more complications than endoscopic ultrasound (Petrov & Savides, 2009). In case of MRCP, it has lower diagnostic yield than endoscopic ultrasound in idiopathic pancreatitis patients (Ortega et al, 2011). Moreover, EUS has several other advantages such as detection of small stones (<5mm), small tumors (Al Haddad & Wallace, 2008) and chronic pancreatitis is limited. The aim of our study was to evaluate the role of EUS in detecting etiologies in idiopathic acute pancreatitis.

## **Materials & Methods**

It was a cross-sectional study with study period of 3 years lasting from January 2014 to December 2017. Total of 109 patients who were referred to the department of gastroenterology of Sir Salimullah Medical College as diagnosed case of acute pancreatitis of unknown etiology after thorough history, examination, investigations especially imaging studies like USG, CT/MRI; were enrolled in this study. Alcoholics, patient suffering from recent infections, history of recent abdominal trauma or surgery and persons taking drugs which may cause pancreatitis were excluded from the study.

All the 109 patients gave informed consent. Their age, sex and demographic features were noted down with interest. Routine blood examination, liver function tests, ultrasonography reports and CT/MRI reports of these patients were collected. Afterwards, all patients underwent endoscopic ultrasound examination in an interventional suite. Endoscopic ultrasound was done under sedation. It was carried out by Fujinon echoendoscope (Model EG-530 UR<sub>2</sub> for radial array and E-530 UT<sub>2</sub> for linear array). The findings of endoscopic ultrasound were written and compared with their respective trans abdominal ultrasound and CT/MRI reports.

The statistical analysis was done by SPSS 20.0 software (SPSS, Inc. USA). Statistical significance was calculated by Pearson Chi square test. Differences in age of the patients were compared by Students't test. Statistical significances of the study was set at <0.05.

## Results

Total of 109 patients took part in the study. Of them, 69 were male and 40 were female with good statistical significance (P=0.03). Total 67 patients were below 40 years of age while 42 patients were above 40 years of age (P=0.01). Among the patients, 81 patients had gall bladder in situ and 28 patients had history of cholecystectomy. Table below shows the results of the study.

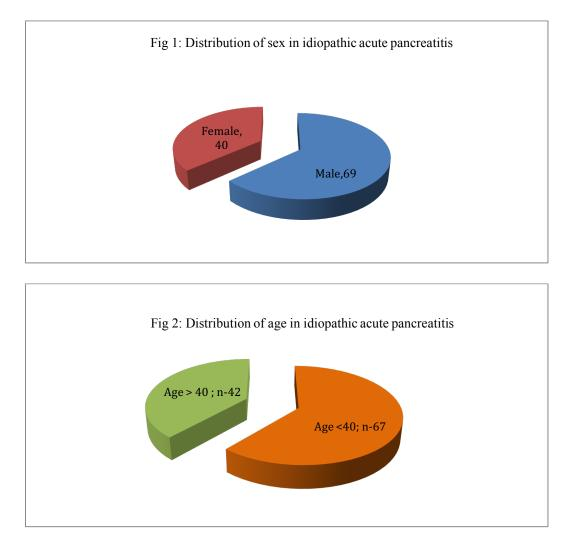

Among the patients, 81 patients had gall bladder in situ and 28 patients had history of cholecystectomy. Table below shows the results of the study.

Parameter	Intact gall bladder group	Cholecystectomy group	Total	P Value
Number of patients	81 (74.3%)	28(25.7%)	109(100%)	0.001
Microlithiasis or GB sludge	20 (24.6%)			
Chronic Pancreatitis	12 (14.8%)	04 (14.3%)	16(14.67%)	0.853
CBD stone or sludge	20 (24.6%)	20 (24.6%)	40(36.7%)	0.001
Biliary ascariasis	08 (9.8%)	06 (21.4%)	14(12.84%)	0.028
Ampullary neoplasm	20 (24.6%)	01 (3.5%)	21(19.27%)	0.001
Small pancreatic head tumor	02 (2.5%)			
Pancreatic divisum	02 (2.5%)			

 Table 1: Comparison between two groups of patients with intact gall bladder and removed gall bladder with endoscopic ultrasound diagnosis (GB- gall bladder, CBD- common bile duct).

Endoscopic ultrasound revealed etiologies in 46 (56.79%) patients previously diagnosed as idiopathic acute pancreatitis having gall bladder in situ. Of the 28 patients suffering from idiopathic acute pancreatitis with cholecystectomy, endoscopic ultrasound revealed etiologies in 13 patients.

#### Discussion

When the etiology could not be identified on initial evaluation of patients suffering from acute pancreatitis or recurrent acute pancreatitis, it can be defined as idiopathic acute pancreatitis (Levy & Geenen, 2001; Somani & Navaneethan, 2016; Lee, Nicholls & Park, 1992). Indication of endoscopic ultrasound in these patients is to find out the etiology to prevent further attacks. The common causes of idiopathic recurrent acute pancreatitis are bile duct stones, gall bladder sludge, microlithiasis, pancreatic cancer and early chronic pancreatitis. Endoscopic ultrasound plays pivotal role to diagnose these conditions (Ortega et al, 2011; Prat et al, 1996; Sahai et al, 1998; Catalano et al, 1998; Dill et al, 1995; Dahan et al, 1996; Baillie, 2001)

Total of 109 patients of acute pancreatitis with unknown etiology were enrolled in the study. Of them 69 were male and 40 were female (P= 0.03) showing higher prevalence in male which is consistent with previous studies conducted in Bangladesh (Ahmed et al, 2016; Ahad, 2016) and Frossard et al in Europe (Frossard, Steer & Pastor, 2008). Moreover, 67 patients were below 40 years of age while 42 patients were above 40 years of age with good significance (P=0.01). It shows idiopathic acute pancreatitis is more common in young age which is consistent with previous studies (Elzouki et al, 2019).In foregone studies, among the patients of idiopathic acute pancreatitis about 20-50% presented with microlithiasis (Liu et al, 2000;Ros et al, 1991;Dill & Dill, 2002;Lee & Nicholls, 1986;Levy, 2002) , 15% with chronic pancreatitis(Wilcox & Kilgore, 2009), 25% with common bile duct stone (Choudhary et al, 2016) and about 3.2% with pancreatic cancer (Tandon & Topazian, 2001). Our study almost resembled those previously found data. In fact, patients having their gall bladder in situ with idiopathic acute pancreatitis showed microlithiasis (24.6%), chronic pancreatitis (14.8%), common bile duct stone (24.6%) and small pancreatic tumor (2.5%) as the main causes. Patients with operated gall bladder showed common bile duct stone (24.6%) and biliary ascariasis (21.4%) as the leading causes in our study. But Choudhary NS et al showed early chronic pancreatitis (38.6%) as the main cause of idiopathic acute pancreatitis

in patients who underwent cholecystectomy (Choudhary et al, 2016). Khuroo MS and associates showed that biliary ascariasis is found in 23% of acute pancreatitis patients in South East Asia which is 21.4% in our study (Khuroo et al, 2016).

There were some limitations in our study especially the findings of endoscopic ultrasound were not compared with ERCP or MRCP findings in all cases. Still this study goes a long way to make the physicians aware of the causes and value of endoscopic ultrasound in diagnosing idiopathic acute pancreatitis.

#### Conclusion

About one-third patients of acute pancreatitis are idiopathic. Diagnosis of exact etiology of these patients, are a challenge for clinicians. Endoscopic ultrasound is a useful means which has a high accuracy to diagnose such cases. So, it should be considered as the first line investigation for the diagnosis and management of patients of acute pancreatitis with uncertain etiology.

#### References

- Ahad, M.A., 2016. Acute pancreatitis- a clinical update. Bangladesh Medical Journal Khulna, 50 (1-2), pp. 35-40.
- Ahmed, K.U., Ahad, M.A., Alim, M.A. and Ekram, A.S., 2016. Clinical profile of acute pancreatitis in a teaching hospital.Bangladesh Medical Journal Khulna, 49(1-2), pp.7-12.
- Al-Haddad, M. and Wallace, M.B., 2008. Diagnostic approach to patients with acute idiopathic and recurrent pancreatitis, what should be done? *World journal of gastroenterology: WJG*, 14(7), pp.1007-10.
- Baillie, J., 2001. What should be done with idiopathic recurrent pancreatitis that remains 'idiopathic'after standard investigation. *JOP*, *2*(6), pp.401-405.
- Bradley, E.L., 1993. A clinically based classification system for acute pancreatitis: summary of the International Symposium on Acute Pancreatitis, Atlanta, Ga, September 11 through 13, 1992. Archives of surgery, 128(5), pp.586-590.
- Catalano, M.F., Lahoti, S., Geenen, J.E. and Hogan, W.J., 1998. Prospective evaluation of endoscopic ultrasonography, endoscopic retrograde pancreatography, and secretin test in the diagnosis of chronic pancreatitis. *Gastrointestinal endoscopy*, 48(1), pp.11-17.
- Choudhary, N.S., Bansal, R.K., Shah, V., Nasa, M., Puri, R., Thandassery, R., Singh, R.R., Bhasin, A., Bhatia, S., Misra, S.R. and Bhagat, S., 2016. Prospective evaluation of yield of endoscopic ultrasonography in the etiological diagnosis of" idiopathic" acute pancreatitis. Journal of Digestive Endoscopy, 7(4), p.133.
- Coyle, W.J., Pineau, B.C., Tarnasky, P.R., Knapple, W.L., Aabakken, L., Hoffman, B.J., Cunningham, J.T., Hawes, R.H. and Cotton, P.B., 2002. Evaluation of unexplained acute and acute recurrent pancreatitis using endoscopic retrograde cholangiopancreatography, sphincter of Oddi manometry and endoscopic ultrasound. *Endoscopy*, 34(08), pp.617-623.
- Dahan, P., Andant, C., Levy, P., Amouyal, P., Amouyal, G., Dumont, M., Erlinger, S., Sauvanet, A., Belghiti, J., Zins, M. and Vilgrain, V., 1996. Prospective evaluation of endoscopic ultrasonography and microscopic examination of duodenal bile in the diagnosis of cholecystolithiasis in 45 patients with normal conventional ultrasonography. *Gut*, 38(2), pp.277-281.
- Dill, J.E. and Dill, B.P., 2002. Microlithiasis and pancreatitis. Gastroinestinal Endoscopy, 56(5), p.784
- Dill, J.E., Hill S., Callis, J., Berkhouse, L., Evans, P., Martin, D., and Palmer, S.T., 1995. Combined endoscopic ultrasound and stimulated biliary drainage in cholecystitis and microlithiasis, diagnosis and outcomes. Endoscopy, 27(6), pp.424-7
- Elzouki, A.N., Alsaed, O., Saeed, A., Ayash, A. and Khan, F.Y., 2019. Incidence and epidemiological features of acute pancreatitis among adult inhabitants in Qatar. *Turkish Journal of Gastroenterology*, 30(1), pp.95-100
- Frossard, J.L., Sosa-Valencia, L., Amouyal, G., Marty, O., Hadengue, A. and Amouyal, P., 2000. Usefulness of endoscopic ultrasonography in patients with "idiopathic" acute pancreatitis. *The American journal of medicine*, 109(3), pp.196-200.
- Frossard, J.L., Steer M.I. and Pastor C.M., 2008. Acute Pancreatitis. Lancet, 371, pp. 143-53.
- Gregor, J.C., Ponich, T.P. and Detsky, A.S., 1996. Should ERCP be routine after an episode of "idiopathic" pancreatitis? A cost-utility analysis. *Gastrointestinal endoscopy*, 44(2), pp.118-123.
- Hisanaga, K., Hisanaga, A., Nagata, K. and Ichie, Y., 1980. High speed rotating scanner for transgastric sonography. *American Journal of Roentgenology*, *135*(3), pp.627-629.

- Irisawa, A., Katakura, K., Ohira, H., Sato, A., Bhutani, M.S., Hernandez, L.V. and Koizumi, M., 2007. Usefulness of endoscopic ultrasound to diagnose the severity of chronic pancreatitis. *Journal of* gastroenterology, 42(17), pp.90-94.
- Khuroo, M.S., Rather, A.A., Khuroo, N.S. and Khuroo, M.S., 2016. Hepatobiliary and pancreatic ascariasis. World journal of gastroenterology, 22(33), p.7507.
- Lee, S.P. and Nicholls, J.F., 1986. Nature and composition of biliary sludge. Gastroenterology, 90(3), pp.677-686.
- Lee, S.P., Nicholls, J.F. and Park, H.Z., 1992. Biliary sludge as a cause of acute pancreatitis. *New England Journal of Medicine*, *326*(9), pp.589-593.
- Levy, M.J., 2002. The hunt for microlithiasis in idiopathic acute recurrent pancreatitis: should we abandon the search or intensify our efforts?. Gastrointestinal endoscopy, 55(2), pp.286-293.
- Levy, M.J. and Geenen, J.E., 2001. Idiopathic acute recurrent pancreatitis. *The American journal of gastroenterology*, 96(9), p.2540.
- Liu, C.L., Lo, C.M., Chan, J.K., Poon, R.T. and Fan, S.T., 2000. EUS for detection of occult cholelithiasis in patients with idiopathic pancreatitis. *Gastrointestinal endoscopy*, 51(1), pp.28-32.
- Neoptolemos, J.P., Davidson, B.R., Winder, A.F. and Vallance, D., 1988. Role of duodenal bile crystal analysis in the investigation of 'idiopathic'pancreatitis. *British journal of surgery*, 75(5), pp.450-453.
- Ortega, A.R., Gómez-Rodríguez, R., Romero, M., Fernández-Zapardiel, S., del Mar Céspedes, M. and Carrobles, J.M., 2011. Prospective comparison of endoscopic ultrasonography and magnetic resonance cholangiopancreatography in the etiological diagnosis of" idiopathic" acute pancreatitis. *Pancreas*, 40(2), pp.289-294.
- Petrov, M.S. and Savides, T.J., 2009. Systematic review of endoscopic ultrasonography versus endoscopic retrograde cholangiopancreatography for suspected choledocholithiasis. *British Journal of Surgery: Incorporating European Journal of Surgery and Swiss Surgery*, 96(9), pp.967-974.
- Prat, F., Amouyal, G., Amouyal, P., Pelletier, G., Fritsch, J., Choury, A.D., Buffet, C. and Etienne, J.P., 1996. Prospective controlled study of endoscopic ultrasonography and endoscopic retrograde cholangiography in patients with suspected common-bileduct lithiasis. *The Lancet*, 347(8994), pp.75-79.
- Ros, E., Navarro, S., Bru, C., Garcia-Pugés, A. and Valderrama, R., 1991. Occult microlithiasis in 'idiopathic' acute pancreatitis: prevention of relapses by cholecystectomy or ursodeoxycholic acid therapy. *Gastroenterology*, 101(6), pp.1701-1709.
- Sahai, A.V., Zimmerman, M., Aabakken, L., Tarnasky, P.R., Cunningham, J.T., van Velse, A., Hawes, R.H. and Hoffman, B.J., 1998. Prospective assessment of the ability of endoscopic ultrasound to diagnose, exclude, or establish the severity of chronic pancreatitis found by endoscopic retrograde cholangiopancreatography. *Gastrointestinal endoscopy*, 48(1), pp.18-25.
- Saleem, R., Raja, O., Aujla, U.I. and Devlin, J., 2015. OC-111 Diagnostic yield of endoscopic ultrasound (EUS) in the evaluation of idiopathic pancreatitis. a single tertiary referral Centre experience.
- Sivak, M.V. and Kaufman, A., 1986. Endoscopic ultrasonography in the differential diagnosis of pancreatic disease: a preliminary report. *Scandinavian Journal of Gastroenterology*, *21*(sup123), pp.130-134.
- Somani, P. and Navaneethan, U., 2016. Role of ERCP in patients with idiopathic recurrent acute pancreatitis. *Current treatment options in gastroenterology*, 14(3), pp.327-339.
- Tandon, M. and Topazian, M., 2001. Endoscopic ultrasound in idiopathic acute pancreatitis. *The American journal of gastroenterology*, *96*(3), p.705.
- Testoni, P.A., Mariani, A., Curioni, S., Zanello, A. and Masci, E., 2008. MRCP-secretin test-guided management of idiopathic recurrent pancreatitis: long-term outcomes. *Gastrointestinal endoscopy*, 67(7), pp.1028-1034.
- Vila, J.J., 2010. Endoscopic ultrasonography and idiopathic acute pancreatitis. *World journal of gastrointestinal endoscopy*, *2*(4), p.107.
- Vila, J.J., Vicuña, M., Irisarri, R., Gonzalez de la Higuera, B., Ruiz-Clavijo, D., Rodríguez-Gutiérrez, C., Urman, J.M., Bolado, F., Jiménez, F.J. and Arín, A., 2010. Diagnostic yield and reliability of endoscopic ultrasonography in patients with idiopathic acute pancreatitis. *Scandinavian journal of* gastroenterology, 45(3), pp.375-381.
- Wilcox, C.M. and Kilgore, M., 2009. Cost minimization analysis comparing diagnostic strategies in unexplained pancreatitis. Pancreas, 38(2), pp.117-121.
- Yusoff, I.F., Raymond, G. and Sahai, A.V., 2004. A prospective comparison of the yield of EUS in primary vs. recurrent idiopathic acute pancreatitis. *Gastrointestinal endoscopy*, 60(5), pp.673-678.